# SPONTANEOUS B-CELL LYMPHOMA IN HAMSTER

LINFOMA ESPONTÂNEO DE CÉL ULAS-B EM liA MS TER

Vitorino M. Santos<sup>1</sup>; Marcus A. Lima<sup>1</sup>; Daniela S. Marquez<sup>2</sup>; Marlene Cabrine-Santos<sup>3</sup>; Eliane Lages-Siiva<sup>4</sup>; Jaqueline M. Matheus<sup>5</sup>; José V. Oliveira-Junior<sup>5</sup> & Luis E. Ramírez<sup>4</sup>

Correspondência: Prof. Dr. Luis Eduardo Ramirez. Disciplina de Parasitologia. Praça Thomaz Ulhoa, 706. CEP 38.025-050 Uberaba-MG; Fone: (034) 3318-258; Fax: (034) 3312-6640. E-mail. parasitofmtm@mednet.com.br

SANTOS VM; LIMA MA; MARQUEZ DS; CABRINE-SANTOS M; LAGES-SILVA E; MATHEUS JM; OLIVEIRA JUNIOR JV & RAMIREZ LE. Spontaneous B-cell lymphoma in hamster. **Medicina, Ribeirão Preto, 35:** 179-183, apr./june2002.

**ABSTRACT:** During anatomopathologic study, including immunohistochemistry, about chagasic pancreatitis experimentally induced in four month aged male non-isogenic hamsters, weighing 107.8 ± 10.9g, lymphoma infiltration was observed in a 15 month-aged normal control animal. The neoplasia was disclosed on the occasion of necropsy studies, 330 days after the beginning of experiment. Similar lymphoma was not found in the remainder normal controls (n=73), nor in the group of infected hamsters age and weight matched (n=94). The neoplasia histopathologic and immunohistochemical changes were consistent with non-Hodgkin diffuse large B-cell lymphoma; nevertheless, the hypothesis of eventual leukemic origin was not entirely excluded. Experimentally induced lymphomas have been related in laboratory animais; however, cases of spontaneously occurring lymphoma have been infrequently described in hamsters. In the present case, the development of the disease could have some relation with the animal aging process.

UNITERMS: Hamster. Spontaneous B Lymphoma. Neoplasm.

#### 1. INTRODUCTION

The lymphoid segrnent of hematopoietic system is the most frequent site of spontaneous neoplasm development in hamsters. The frequency of lymphoid neoplasms and the occurrence of horizontally transmitted cases have strengthened the hypothesis that they have an underlying viral etiology and may appear to over a year following exposure to an infectious agent as neonates (1,2,3).

The scanty necropsy reports of lyrnphoma occurring in hamsters are often cases of hematologic malignancies experimentally induced. We report a case of spontaneous diffuse large cell lymphoma of B-cell lineage detected in a normal control hamster.

#### 2. MATERIALS AND METHODS

The procedures with the hamsters were in accordance to the Guide for the Care and use of Laboratory Animals from the National Institute of Health<sup>(4)</sup>, and had ethical approval in our Institution.

Four month-aged male non-isogenic hamsters (Mesocricetus auratus) weighing  $107.8 \pm 10.9g$  were initially infected, and reinfected each 75 days later, by peritoneal route, with 2,000 blood forms of the *Trypanosoma cruzi* Vic strain (n=94). Non-infected male hamsters, age and weight-matched, constituted the normal control group (n=73). The hamsters were housed in rigid plastic cages and fed with industrial (NUVILAB CRI®, Colombo-PR) pelleted low-fat diet

<sup>&</sup>lt;sup>1</sup> Docente. Departamento de Clínica Médica. <sup>2</sup> Pós Graduanda. Curso de Mestrado em Medicina Tropical. <sup>3</sup>Farmacêutica Bioquímica. Departamento de Ciências Biológicas. <sup>4</sup>Docente. Departamento de Ciências Biológicas. <sup>5</sup>Acadêmicos. Faculdade de Medicina do Triângulo Mineiro, Uberaba-MG.

(54% carbohydrate, 23% protein and 4% fat) and tap water ad *libitum*.

Before sacrifice, each animal was submitted to light ether inhalation anesthesia <sup>(5)</sup>. The liver and spleen were weighed in a precision scale during necropsy routine. For light microscopy study, the samples were fixed in 10% neutral buffered formalin, embedded in paraffin, then cut at 5 and stained with hematoxy-lineosin (HE).

The imrnunohistochemical analysis to detect the antigens CD20CY (DAKO, M755), CD45RO (DAKO, M742), CD45RB (DAKO, M701), kappa (DAKO, A191) and lambda (DAKO, K614) was performed, in sections from paraffin-embedded tissue, by streptavidin-biotin-peroxidase method (LSAB plus, DAKO, K690), according to the kit instructions (DAKO, Carpinteria, USA). The primary antibodies were utilized overnight at 4°C, and in the following dilutions: CD20CY 1:500, CD45RO 1:500, CD45RB 1:800, kappa 1:40,000 and lambda 1:50. To reveal the detection system, 3-amino-9-ethyl-carbazole 0.048% (SIGMA, A5754) and hydrogen peroxide 0.0097% were used. Sections of normal human lymph node served as positive controls for the immunohistochemical study, and negative controls were sections of each sample tested without using primary antibodies.

# 3. PATHOLOGIC FINDINGS

In one of the normal control animais weighing 167g, ascites, lung infiltrates, discrete enlargement of the heart and right epididymis, in addition to massive enlargement of liver (1 9.2g; 11.5% of body weight) and spleen (2.8g; 1.6% of body weight) were observed (Figure 1). Comparatively, the mean weights of liver and spleen from other normal age-matched controls were, respectively, 5.3g (3.9% of body weight) and 0.12g (less than 0.1% of body weight). The liver and spleen showed homogeneous diffuse infiltrate of lymphoid cells containing large vesicular nuclei with one to three evident nucleoli and indistinct cytoplasm (Fig ure 2). Similar histopathological findings were seen in myocardium, lung, kidney, pancreas, epididymis, small and large intestine, in addition to abdominal skin and bone marrow. Another important finding was the increased number of mononuclear cells inside veins and arteries examined. No lymph node enlargement was detected, bul a dermal plaque (3.0 x 1.0cm) was evident in lhe periumbilical area. The aspect of the organs and of the lymph nodes was normal in lhe remainder 73 non-infected control hamsters.

The neoplastic cells were negative to T-cells (CD45RO, CD45RB), in addition to kappa and lambda markers; however, they were positive to B-cells marker CD20CY, and the diagnosis of large cell lymphoma of B-cell lineage was confirmed (Figure 3).

## 4. DISCUSSION

The autors describe a diffuse malignant non-Hodgkin B-cell lymphoma spontaneously occurring in a hamster. The disease was found in stage IV. wide-spread in extra nodal sites including bone marrow and blood. However, the intense mononuclear cells infiltration in bone marrow (Figure 4) and their presence in circulating blood could favor a possible leukemic origin in this lymphoproiiferative process.

Hamsters are susceptible to many experimentally induced neoplasms; however, the incidence of spontaneous neoplasm in this animal is considered low under 2 years of age<sup>(6,7,8)</sup>. Lymphoreticular neoplasms are enclosed in lhe second group in frequency, coming afler the adrenal cortex endocrine neoplasms<sup>(7)</sup>. The neoplasm's most common site is on peripheral lymph nodes. The organs more often involved are the bowel, liver, kidney and spleen, although neoplasm infiltrates and white nodular masses can be found in several other body sites. The histological appearance is variable, some showing only immature lymphocytes and others more pleomorphic cells. Large cell lymphoma is the most common cell pattern, but histiocytic or plasma cell differentiated and lymphocytic neoplasms have also been described (3,6,9).

Spontaneously occurring lymphoma has been transplantable, both by subcutaneous and intravenous route, with metastases preferentially in lungs, liver, spleen, kidney and pancreatic lymph nodes <sup>(10)</sup>. In this case, lhe animal was a 15 month-aged hamster pertaining to the normal control group, and a spontaneous large cell lymphoma of B-cell lineage was characterized, in the absence of lymph node changes.

The most impressive gross finding in this case was the giant enlargement of liver and spleen especially considering that they were, respectively, 3.6 and 23 times heavier than those organs from other normal age-matched contro i hamsters.

As the accumulated experience in our Laboratory have demonstrated in relation to many other antibodies originally designed to human cases, those used in this study may be, as well, useful in hamsters.



Figure 1. Comparison-between liver (L) and spleen (S) massive enlargement due to lymphoma (L1 and S1) and the normal aspect of the organs (L2 and S2)  $^{\circ}$ 



Figure 2. Liver section showing homogeneous diffuse infiltrate of lymphoid cells (arrowheads) characterizing a large cell lymphoma of B-cell lineage (HE  $\times$ 200).

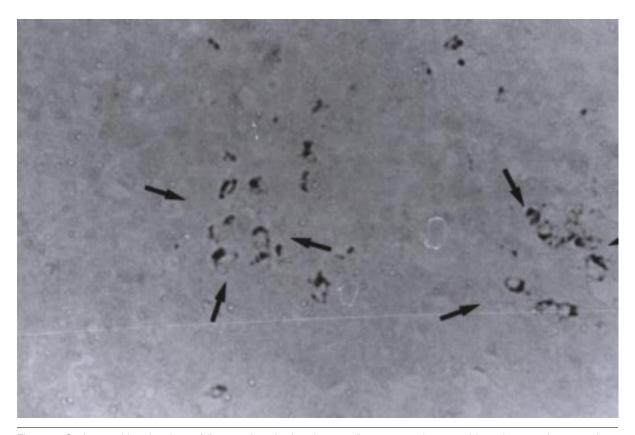

Figure 3. On immunohistochemistry of liver section, the lymphoma cells permeate the normal hepatic parenchyma, and are positive (arrows) to B-cells marker CD2OCY (x400).

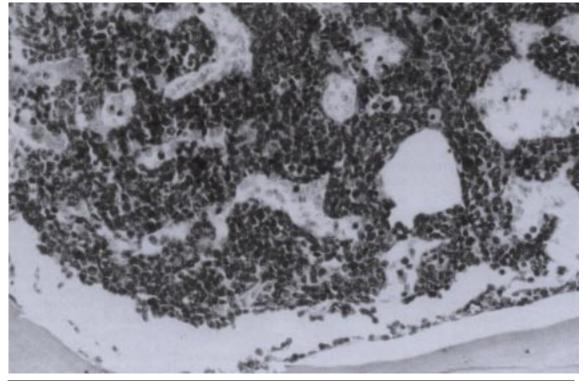

Figure 4. Bone marrow section showing diffuse and massive mononuclear cells infiltration (HE x200).

Considering the fact that lymphoma may appear over a year after neonate hamster exposure to viral infections <sup>(3,11)</sup>, it could be an eventual possibility in the present case. Nevertheless, as this animal had already surpassed 60% of the hamster's 2 years mean lifespan other likely explanation would be the lymphoma development naturally associated to the animal aging, as have been postulated in some cases<sup>(7,8,11)</sup>.

Another concern in this case is about the distinction between lymphoma and lymphocytic leuke-

mia. Moreover, the Iymphoma involvement of bone marrow plus increased number of mononuclear cells in blood may indicate an evolution to leukemia.

### **ACKNOWLEDGEMENTS**

We are thankful to Dr. Hélio Moraes de Souza for expert assistance in hematology, and to FUNEPU and CAPES / ICCTI for financial support.

SANTOS VM; LIMA MA; MARQUEZ DS; CABRINE-SANTOS M; LAGES-SILVA E; MATHEUS JM; OLIVEIRA JUNIOR JV & RAM1REZ LE. Linfoma espontâneo de céluias-B em hamster. **Medicina, Ribeirão Preto, 35**: 179-183, abr./jun. 2002.

**RESUMO:** Durante estudo anatomopatológico, incluindo imunoistoquímica, sobre pancreatite chagásica, experimentalmente induzida em hamsters machos, não-isogênicos, com quatro meses de idade, pesando 107,8 ± 10,9g, infiltração por linfoma foi observada em um animal-controle normal, com 15 meses de idade. A neoplasia foi notada na ocasião da necropsia, 330 dias após o início do experimento. Lirifoma similar não foi achado nos demais controles normais (n=73), nem nos hamsters do grupo infectado, pareados para peso e idade (n=94). As alterações histopatológicas e imunoistoquímicas foram consistentes com linfoma difuso, não-Hodgkin, de grandes céiulas-B; porém, a hipótese de eventual origem leucêmica não foi inteiramente excluída. Linfomas experimentalmente induzidos têm sido relatados em animais de laboratório; entretanto, relatos de caso de linfoma, ocorrendo espontaneamente em hamsters, não têm sido freqüentes. No presente caso, o desenvolvimento da doença poderia ter alguma relação com o processo de envelhecimento.

UNITERMOS: Hamster. Linfoma B Espontâneo.\_Neoplasia.

### REFERENCES

- 1 COGGIN-JUNIOR JH BELLOMY BB; THOMAS KV & POLLOCK WJ. B-Cell and T-Cell lymphomas and other associated diseases induced by an infectious DNA viroid-like agent in hamsters (Mesocricetus auratus). Am J Pathol 110: 254-266, 1983.
- 2 Mc MARTIN DN. Morphologic lesions in aging Syrian hamsters. **J Gerontol 34:** 502-511, 1979.
- 3 STRANDBERG JD. Neoplastic diseases. In: VAN HOOSIER JUNIOR GL & McPHERSON CW, eds. Laboratory hamsters. Academic Press, Orlando, p. 157-178, 1987.
- 4 NIH Guide. Revised Guide for the Care and Use of Laboratory Animals, Volume 25, No 28. National Academy Press, Wash ington, DC, 1996.
- 5- MAKINO T; USUDA N; RAO S; REDDY JK & SCARPELLI DG. Transdifferentiation of ductular cells into hepatocytes in regenerating hamster pancreas. Lab Invest 62: 552-561, 1990.
- 6 VAN HOOSIER-JUNIOR GL & TRENTIN JJ. Naturally occurring tumors of the Syrian hamster. Prog Exp Tumor Res 23: 1-12, 1979.

- 7 HARKNESS JE & WAGNER JE. Neoplasia in the hamster. In The biology and medicine of rabbits and rodents. Williams & Wilkins, Philadelphia, p. 254-255, 1995.
- 8 HOMBURGER F. Background data for tumor incidence in control animais (Syrian hamsters). Prog Exp Tumor Res 26: 259-265, 1983.
- 9- POUR P; MOHR U; ALTHOFF J; CARDESAA & KMOCH N. Spontaneous tumors and common diseases in two colonies of Syrian hamsters. IV. Vascular and lymphatic systems and lesions of other sites. J Natl Cancer Inst 56: 963-974, 1976.
- 10 Lt H; HESSE B & GOERTTLER K. A spontaneous trans plantable lymphosarcoma of the Syrian golden hamster (Mesocricetus auratus): experimental induction of metastases after subcutaneous and intravenous inocula tion. Exp Pathol 25: 57-63, 1984.
- 11 CUALING HD; POVOSKI SP; YASSIN RS; FENOGLIO-PREISER CM & BELL-JUNIOR RH. Hematologic malignancies develop ing in Syrian golden hamsters during induction of pancreatic carcinoma. Carcinogenesis 17: 1983-1988, 1996.

Recebido para publicação 08/06/2001

Aprovado para publicação 28/06/2002